# IDENTIFICATION OF HEALTH LITERACY DISPARITY

DELIVERING PATIENT-FRIENDLY RADIOLOGY REPORTS TO SPANISH-SPEAKING POPULATIONS

# BACKGROUND

- > The 21st Century Cures Act ensures patients immediate web access to radiology reports
- > Radiology reports in the US are written in English
- > Spanish is the second most common language used in the US and is the preferred language of 17% of the population where this study was conducted
- > The RSNA and ACR both identify Health Equity and Literacy as a priority
- To address healthcare disparities, we first need to identify where they exist

## PURPOSE

Assess the utilization rate for patient friendly radiology report definition viewing in Spanish and compare this to the proportion of Spanish-speaking patients in the population served by this study

## METHODS

- All patients at 10 outpatient imaging centers receive their imaging reports in a web-based interactive patient portal with lay language definitions and diagrams
- The default language is English, but the interactive report has a toggle switch that patients can use to display the content in Spanish
- ➤ Because the population in this city is 31% Latino and 57% of those identify Spanish as their primary language we would **expect up to 17%** of our patient population to prefer to view patient friendly explanations in Spanish
- We analyzed data over a 1.5-year period to determine how many definitions were viewed in Spanish compared to English



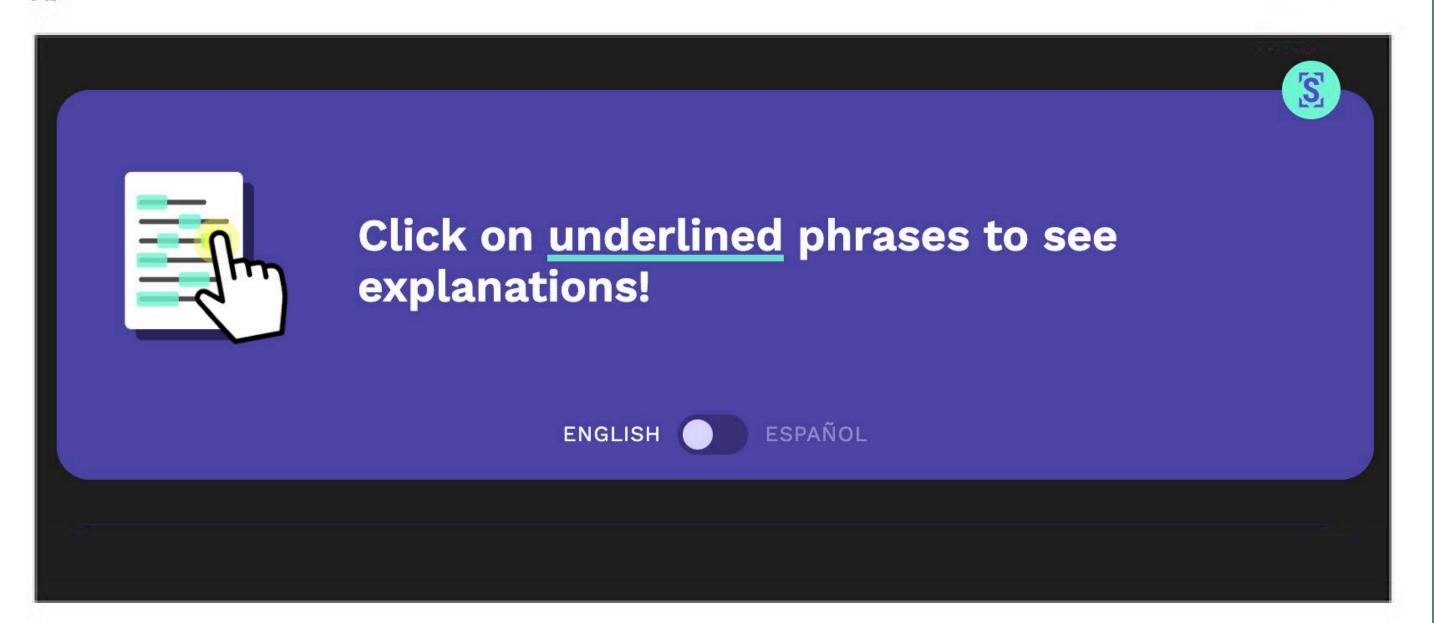

B.

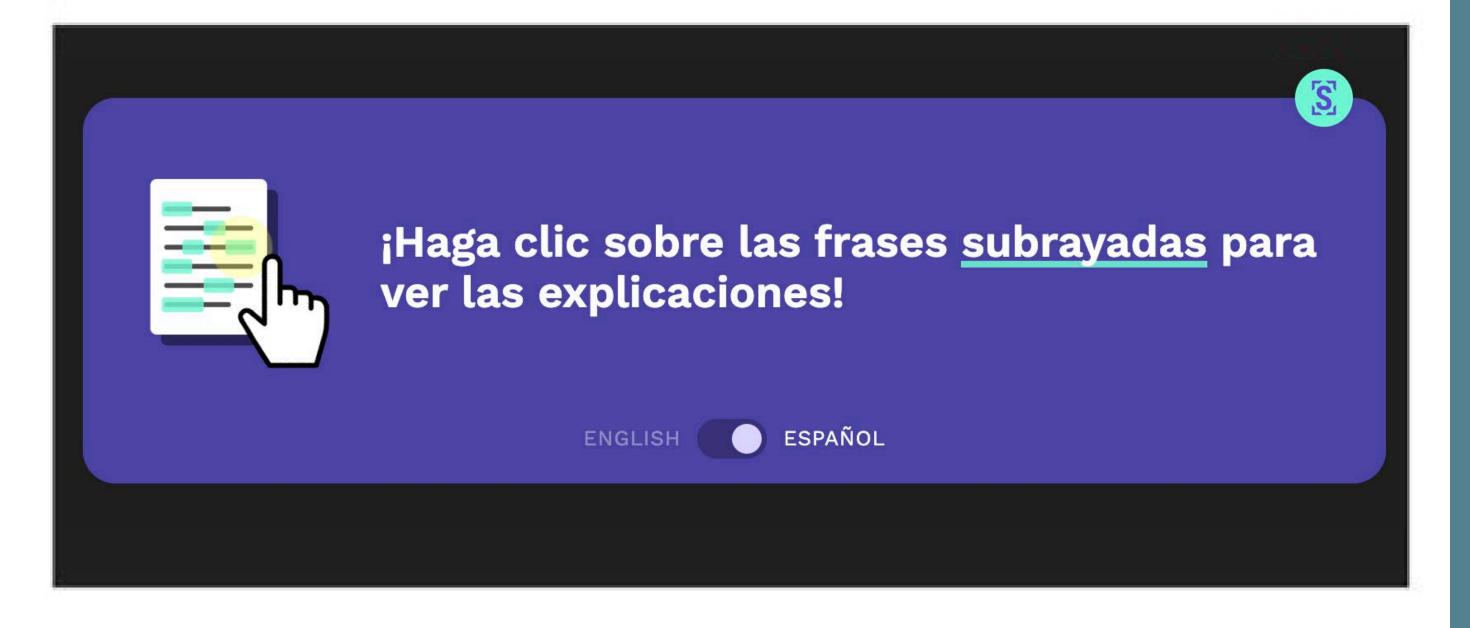



## **MRI Lumbar Spine**

Performed October 15, 2021



Report by Dr. Jennifer Kemp

**EXAM:** MRI Lumbar Spine without contrast

**INDICATION:** M54.56 Low back pain, Lumbar region

**COMPARISON:** Lumbar spine radiographs 5/1/2019

TECHNIQUE: Multiplanar, multisequence MR imaging of the lumbar spine was performed without intravenous contrast.

#### FINDINGS:

Marrow signal is normal. The conus medullaris terminates at approximately L1. Normal alignment. There is a mild anterior wedge deformity at L3, unchanged compared with the prior radiographs. Vertebral body height is otherwise maintained.

L1-L2: Mild disc desiccation. No significant disc bulge. No spinal canal stenosis or neural foraminal narrowing.

L2-L3: Mild disc desiccation. No significant disc bulge. No spinal canal stenosis or neural foraminal narrowing.

L3-L4: Small circumferential disc bulge. No spinal canal or neural foraminal narrowing.

L4-L5: Small posterior disc protrusion indents the thecal sac. No significant spinal canal stenosis. Moderate bilateral neural foraminal stenosis due to facet arthropathy.

L5-S1: Moderate disc height loss and dessication. Small circumferential disc bulge. No spinal canal stenosis. Moderate bilateral neural foraminal stenosis due to facet arthropathy.

Visualized portion of the <u>sacrum</u> is normal. Visualized <u>paraspinous</u> and <u>retroperitoneal soft tissues</u> are unremarkable.

#### **IMPRESSION:**

- 1. Moderate bilateral neuroforaminal stenosis at L4-L5 and L5-S1 secondary to facet arthropathy.
- 2. Small disc protrusion at L4-L5. No spinal canal stenosis.



#### circumferential disc bulge

### Abombamiento circunferencial del disco

En la columna vertebral, un abombamiento circunferencial del disco es un empujón hacia el exterior del material del disco en todas las direcciones. Si se imagina un disco apretado entre dos huesos de la columna vertebral, y si aprieta a los huesos juntos, el disco blando se abultaría hacia fuera por todos los lados (como prensar hacia abajo la parte superior de una pelota de goma). Si el abultamiento se agranda puede ejercer presión sobre los nervios cercanos, lo cual puede causar dolor. Los abultamientos pequeños del disco como estos son comunes y quizás no causen ningún síntoma.

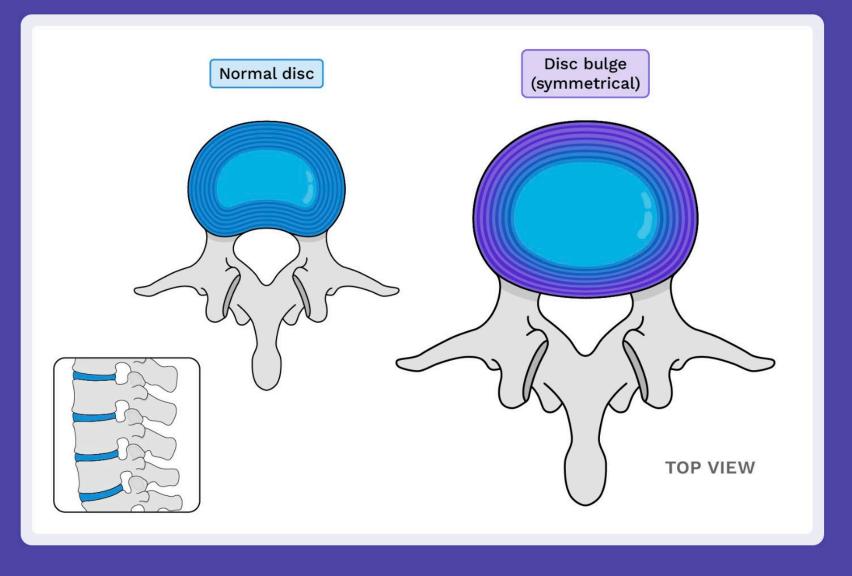







## RESULTS

Over an 18-month period 404,115 patient-friendly definitions were viewed by patients in an interactive format

Of the 404,115 definitions viewed, >99% (402,445) were viewed in English

Of the 404,115 definitions viewed, 0.1% (1670) were viewed in Spanish

96%

98%

Spanish language content
stated that the definitions and diagrams help them to understand their reports

of patients who utilized

English language content

stated that the definitions and diagrams help them to understand their reports

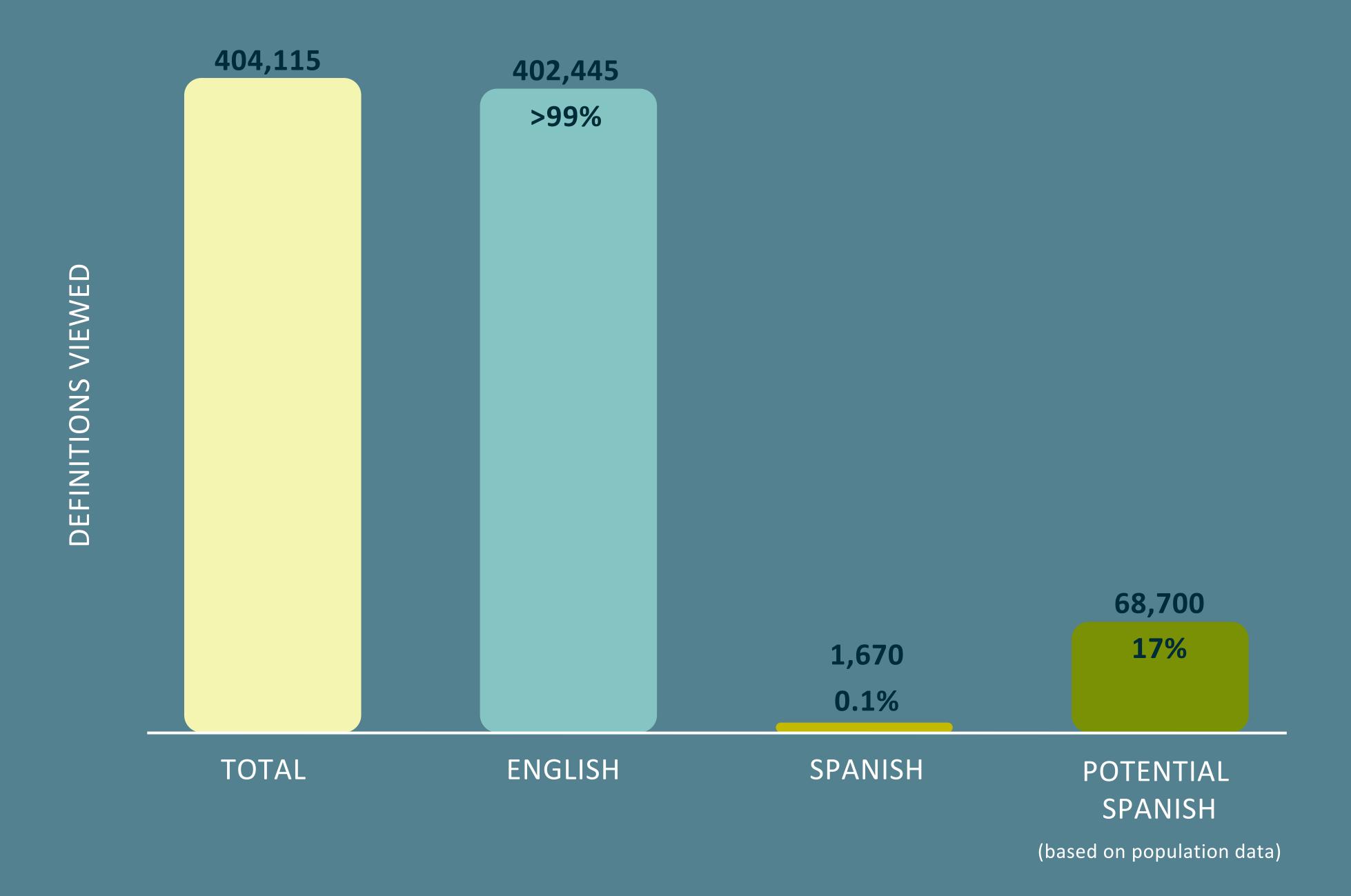

## CONCLUSION

- ➤ Based on population data we would **expect up to 17%** of our patient population to prefer to view their interactive web-based patient friendly radiology report in Spanish
- > Yet only 0.1% of our patient population who viewed their online report utilized the Spanish language feature
- **Additional efforts are needed** to improve radiology report **accessibility** for Spanish-speaking patients.

Simply providing a toggle switch to choose between Spanish and English is not enough to overcome this health literacy disparity